

"Par" for the Course: An Interesting Case of Anemia in an Immunocompromised Patient

Johnny Cai, DO¹, Emilio Sulpizio, MD¹, Emily Fay, MD², Michael Heinrich, MD²

¹Department of Internal Medicine, ²Department of Hematology and Medical Oncology, Oregon Health and Science University

Introduction

- Anemia is a commonly encountered lab abnormality in the outpatient setting. Often, a thorough history and physical, iron and nutritional studies are adequately revealing. However, as we demonstrate, a simple lab abnormality can often be more complex.

Clinical Presentation

- A 30-year-old female with noncompaction cardiomyopathy, on chronic immunosuppression with mycophenolate, tacrolimus and prednisone developed subacute progressive anemia two months after orthotopic heart transplant
- History negative for melena, hematochezia or hematuria; positive for heavy menses with 10-12 days of bleeding which subsequently resolved following transplant
- On presentation: afebrile, HR 99, BP 132/72, RR 16, normal oxygenation. Physical examination was unremarkable.

Initial Labs

- Normal white count, hemoglobin of 6.7 with progressive downtrend to 4.4, Hct 20.7, MCV 79.9, RDW 47.1, reticulocyte count of 0.2, and platelets of 444.
- Ferritin of 1532 and iron sat of 65%. Homocysteine and MMA levels were within normal limits. EPO was appropriately elevated at 762, with normal LDH and haptoglobin
- EBV and CMV negative. Parvovirus-B19 PCR was positive with a quantitative PCR of > 100,000,000 IU/mL

ALGORITHM OF THE PHYSIOLOGIC CLASSIFICATION OF ANEMIA



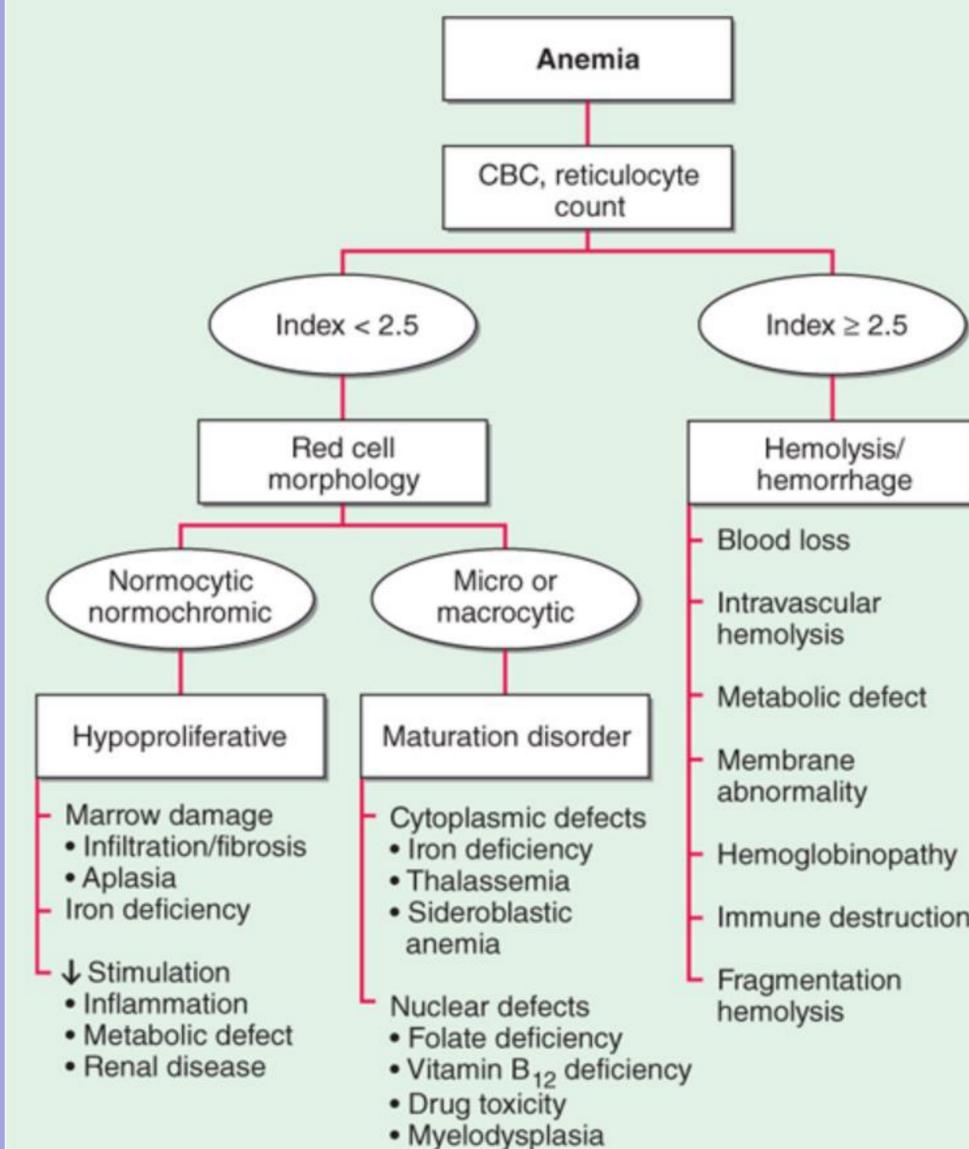

Source: J.L. Jameson, A.S. Fauci, D.L. Kasper, D.L. Longo, J. Loscalzo: Harrison's Principles of Internal Medicine, 20th Edition Copyright McGraw-Hill Education



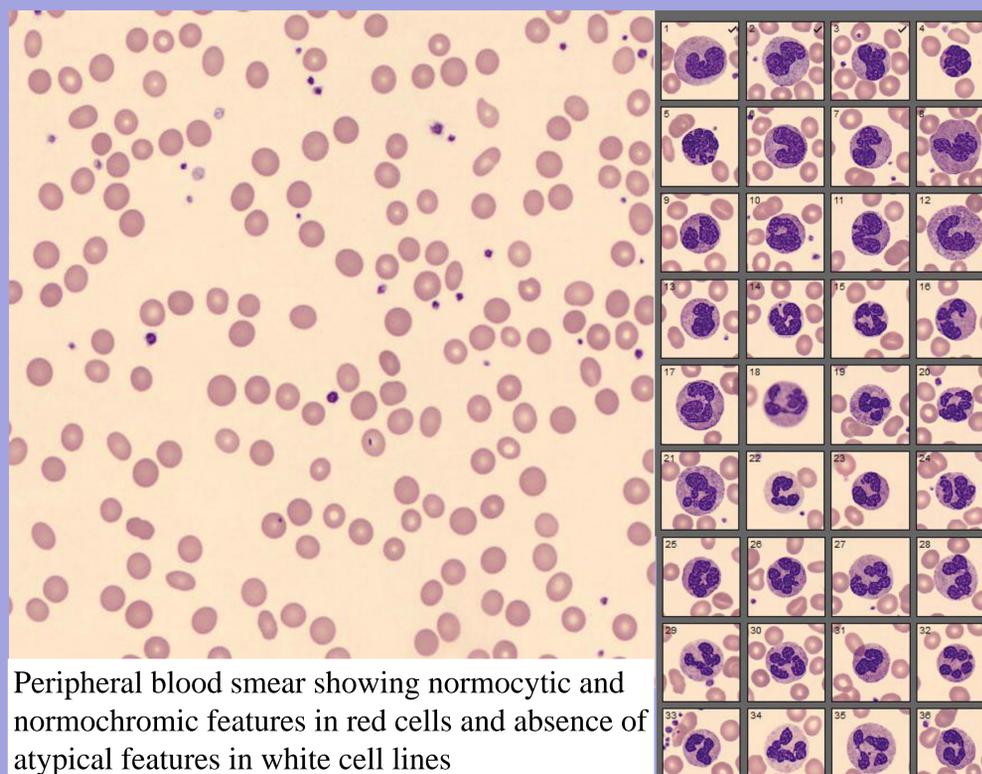

Discussion

- Anemia is a commonly encountered lab abnormality in the outpatient setting with an extensive workup
- Parvovirus-B19 is a single-stranded DNA virus that replicates in erythroid progenitor cells
- Parvovirus-induced red cell aplasia is classically reported in patients with increased red cell turnover (sickle cell disease) but has been reported in immunosuppressed patients post-transplant
- Diagnosis involves serologic analysis of IgM and IgG antibodies recognizing viral capsid antigens (VP1 and/or VP2) or nucleic acid detection (NAAT)
- Treatment involves supportive red blood cell transfusion and in patients with chronic infection more aggressive therapy with IVIG

Learning Points

- Anemia is a common diagnosis, especially in the outpatient setting, and is often attributed to chronic disease or benign causes.
- When faced with a rapidly progressive red cell aplasia, and a negative workup for textbook etiologies, continue to keep a broad differential in mind, especially in the setting of a complex medical substrate

References

- Means, Robert T. Pure red cell aplasia. Blood 2016 128:2504-2509
- Rosangela Invernizzi, Raffaella Bastia & Federica Quaglia. Pure red cell aplasia caused by parvovirus B19 in a heart transplant recipient. Clin Case Rep. 2016 Sep; 4(9): 870-871.
- Shao, Emily X., MBBS; Wang, Christopher S.W., MBBS; Javorsky, George, MBBS. Parvovirus B19 Induced Red Cell Aplasia in a Heart Transplant Patient Diagnosed on Pleural Fluid. Transplantation: Aug 2018 - Volume 102 - Issue 8 - p e367-e368